ORIGINAL ARTICLE

Maria Luiza Diniz de Sousa Lopes ¹ Caio César da Silva Barros ² Maurília Raquel de Souto Medeiros ² Márcia Cristina da Costa Miguel ¹ Lélia Batista de Souza ¹ Pollianna Muniz Alves ³ Éricka Janine Dantas da Silveira ¹ Evaluation of CD₅₇+ cells in oral squamous cells carcinoma and their relationship with clinicopathological parameters

Abstract:

Introduction: The immune response occurring in the tumor microenvironment is very complex. Surface molecule CD57 can be expressed by natural killer cells and/or activated T lymphocytes, which are key cellular types in the cancer immunity. **Objectives:** This study investigated CD57 immunoexpression in immune cells of oral squamous cell carcinoma (OSCC) and verified its association with clinicopathological features. **Methods:** Paraffin-embedded sections of 45 OSCCs were submitted to morphological and immunohistochemical analysis using anti-CD57 antibody. Relationship between the expression of CD57 and clinicopathological grade of malignancy) was verified by Pearson's Chi square, and Fisher exact statistical tests. **Results:** The majority (64.4%) of the OSCCs analyzed affected subjects of male gender and over 40 years old (68.9%). There was a significant association between histological grade of malignancy and presence of lymph node metastasis, as well as clinical stage (p<0.05). Conclusions: The results suggest that CD57+ cells immune cells infiltration is a consistent finding in OSCC, regardless of clinicopathological features of these tumors.

Keywords: Mouth Neoplasms; Antigens, CD57; Immunohistochemistry.

 ¹ Federal University of Rio Grande do Norte, Department of Dentistry, Natal, RN, Brazil.
 ² Federal University of Rio Grande do Norte, Natal, RN, Brazil.
 ³ States University of Paraíba, Department of Dentistry, Campina Grande, PB, Brazil.

Correspondence to: Nome. E-mail: AAAA@hotmail.com

Article received on April 7, 2017. Article accepted on May 31, 2017.

DOI: 10.5935/2525-5711.20170010

INTRODUCTION

Several studies showed that inflammatory infiltrate characteristics play an important role in the oral squamous cells carcinoma (OSCC) biological behavior¹⁻³. In 1970, Burnet⁴ described that the host immune system is responsible for surveillance, recognition and destruction of transformed cell clones before giving rise to tumors, in addition to possess the ability to destroy tumors already formed. Currently, it is known that immune components in tumor microenvironment may prevent cancer progression, but can also promote tumor growth^{1,5}. Therefore, many studies have been focusing on the participation of the immune system in the tumor microenvironment, aiming to discover new prognostic factors and therapeutic targets.

The main types of immune cells defending the host against cancer are cytotoxic cells, such as natural killer (NK) cells in innate immunity and CD8⁺ cytotoxic lymphocytes in the acquired immunity⁶. Surface molecule CD57, also known as HNK-1 or Leu-7, is a glycoprotein present in NK cells going through terminal differentiation⁷, therefore many authors have been using CD57 as a marker for NK cells,^{1,5}. However, CD57 is not restricted to NK cells, since it is also expressed by activated T cells, including CD4⁺CD57⁺ and CD8⁺CD57⁺ T cells, which lack proliferative capacity, but are able to secrete cytokines^{8,9}.

CD57 protein has been used to investigate the functional immune response in patients with cancer and other diseases with significant involvement in the inflammatory component, such as auto-immune diseases⁷. In tumor biology, CD57⁺ cells infiltration is associated to better prognosis in several types of cancer^{10,11}, including OSCC^{1,12}.

In this light, this study aimed to investigate the immunohistochemical expression of CD57 in OSCCs microenvironment; and evaluate if this expression shows association with clinical and histopathological parameters.

METHODS

Tissue specimens and Clinical data

This study was approved by an institutional ethics committee (Protocol No. 266.863/2013), and consists of a retrospective analysis of 45 OSCCs stored tissue blocks diagnosed between 2002 and 2012 in two oral pathology services. The sample included all cases with specimens that had sufficient amount of biological material for morphological and immunohistochemical analysis. All cases of squamous cells carcinoma (SCC) of the lip and base of tongue, as well as cases previously treated with chemotherapy or radiotherapy were excluded. Data regarding gender, age, ethnicity, habits, location of lesions, presence or absence of lymph node metastasis and clinical stage according to the tumornode-metastasis (TNM) system were obtained from the medical records.

Morphological study

Paraffin sections (5 μ m) were routinely prepared and stained with Hematoxylin & Eosin for examination by light microscopy. Histopathological grading of malignancy was performed as proposed by Bryne¹³. Four parameters were analyzed in the tumor invasive front: degree of keratinization, cellular pleomorphism, invasion pattern, and inflammatory infiltrate intensity. Score of 0 to 4 was attributed to each parameter and cases with a total score ≤ 8 were classified as low-grade and those with score > 8 were classified as high-grade malignancy as performed by Silveira et al.¹⁴.

Immunohistochemistry

Formalin-fixed paraffin-embedded tissues were cut into 3-µm thick sections and mounted on organosilanecoated slides (3-aminopropyltriethoxy-silane; Sigma Chemical Co., St. Louis, MO, USA). The material was submitted to immunohistochemistry technique by the streptavidin-biotin method (LSAB, Labeled Streptavidin Biotin) using a monoclonal antibody anti-CD57 (clone 8144B; Dako North America, Inc., Carpinteria, CA, USA) with 1:100 dilution, antigen retrieval in TRIS/ EDTA solution (pH 9.0) for 3 minutes in Pascal and incubation of 60 minutes. The reaction was developed with diaminobenzidine (DAB) as chromogen and the specimens were counterstained with Mayer's hematoxylin and mounted in Erv-resin (Easy Path®). Healthy cervical lymph node specimen was used as a positive control, while replacement of primary antibody with bovine serum albumin was used for negative control.

Analysis of immunostained cells

All slides were scanned for immunostaining analysis (Pannoramic MIDI, 1.15 SPI, 3D HISTECH[®], Budapest, Hungary) and Pannoramic Viewer 1.15.2 software (3DHISTECH[®], Budapest, Hungary) was used to examine the whole specimen. Tumor invasion front areas with greater immunoreactivity were chosen. From the chosen areas, photographs of 5 consecutive fields (100µm) were taken and exported to Imaging Processing and Analysis in Java software (ImageJ[®], National Institute of Mental Health, Bethesda, Maryland, USA) for cell counting.

Cells exhibiting brown staining in the cytoplasm or plasma membrane were defined as positive, regardless of the staining intensity. After the sum of the values obtained in each field, the mean positive cells for each case was calculated. The median value of the mean $CD57^+$ cells were used as parameter to classify the cases as presenting low expression (mean of positive cells < median value) and high expression (mean of positive cells > median value).

Statistical analysis

Data originally presented in Excel[®] format (Microsoft[®] Office XP Professional) were exported to Statistical Package for the Social Sciences software (version 20.0; SPSS, Inc., Chicago, IL) for statistical analysis. Pearson's Chi-square or Fisher exact test were used to evaluate the association between CD57 expression in OSCC and the clinicopathological variables, as well as between clinical and morphological data. All tests were two-sided, and *p*-values of less than 0.05 were considered statistically significant.

RESULTS

Forty-five patients with OSCC were intentionally selected to this research. Table 1 shows the demographic, clinical and morphological data. Twenty-nine individuals (64.4%) were male and 16 (35.6%) were female. The mean age was 53.36 ± 16.75 years, ranging from 23 to 79. Thirty-one patients (68.9%) were aged over 40, while only 14 (31.1%) were aged equal or less than 40 years. With regard to skin type, 26 patients exhibited dark brown/black skin (57.8%), while 19 (42.2%) were lightskinned. Almost all OSCCs (n = 41; 91.1%) composing the present sample affected the tongue. Most patients had no habits related to alcohol consumption or smoking (42.2%), while 11 reported synergistic use of tobacco and alcohol (24.4%).

Regarding clinical stage (TNM), seventeen (37.8%) patients were classified as stage III, followed by stage II (35.6%). Metastasis in cervical lymph nodes was detected in 37.8% of cases and 28 (62.2%) were classified as high-grade of malignancy, whereas 17 (37.8%) as low-grade. Table 2 shows that the OSCCs studied demonstrated a highly significant association (p<0.001) between clinical variables (metastasis in cervical lymph

Table 1. Sample profile a	ccording to	demographic,	clinical a	nd his-
tological features.				

Variable	n (%)
Gender	
Male	29 (64.4)
Female	16 (35.6)
Age	
\geq 40 years	32 (71.1)
< 40 years	13 (28.9)
Type of skin	
Light	19 (42.2)
Dark Brown/Black	26 (57.8)
Habits*	
None	19 (50.2)
Alcohol consumption	1 (2.6)
Tabagism	7 (18.4)
Alcohol consumption + Tabagism	11 (28.9)
Location	
Tongue	41 (91.1)
Gingiva	2 (4.4)
Palate	1 (2.2)
Floor of the mouth	1 (2.2)
Clinical Stage (TNM)	
Stage I	9 (20.0)
Stage II	16 (35.6)
Stage III	17 (37.8)
Stage IV	3 (6.7)
Metastasis to lymph nodes	
Yes	17 (37.8)
No	28 (62.2)
Histological grade of malignancy	
Low grade	17 (37.8)
High grade	28 (62.2)

*In seven cases, this information was unavailable.

Table 2. Absolute and relative distribution of high and low grade of malignancy OSCCs according to metastasis to lymph nodes and clinical stage.

clinical stage.					
Parameters	Histological grade of malignancy		TOTAL	(1)	
	High grade n (%)	Low grade n (%)	n (%)	$p^{(1)}$	
Metastasis to lymph 1	nodes				
Absence	11 (39.3)	17 (60.7)	28 (100.0)	-0.001*	
Presence	17 (100.0)	0 (0)	17 (100.0)	<0,001*	
Clinical Stage (TNM)					
Stages I and II	9 (37.5)	15 (62.5)	24 (100.0)	<0.001*	
Stages III and IV	19 (90.5)	2 (9)	21 (100.0)	<0,001*	

⁽¹⁾ Pearson's Chi-square test. * Results are statistically significant.

nodes and clinical stage) and histopathological grade of malignancy. All cases exhibiting metastasis in cervical lymph nodes showed a high grade of malignancy and most of cases with advanced clinical stages were high-grade tumors (n=19; 90.5%).

CD57 immunostaining was observed predominantly in the membrane and sometimes, in the cytoplasm of mononuclear rounded shape inflammatory cells present in the stroma at invasion front of all OSCC analyzed. A high CD57 expression (Figure 1) was observed in 23 (51.1%) cases and a low expression (Figure 2) was present in 22 (48.9%) cases. No significant association was observed between the clinical (age, metastasis to lymph nodes and clinical stage) variables and CD57 immunoexpression, neither between this expression and histological grade of malignancy (Table 3).

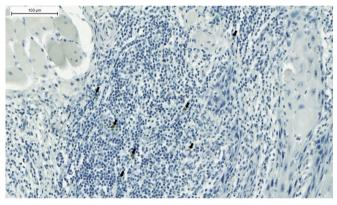

Figure 1. Photomicrograph showing CD57 expression (arrows) at invasive front of high-grade of malignancy OSCC (LSAB; Bar indicates $100 \mu m$).

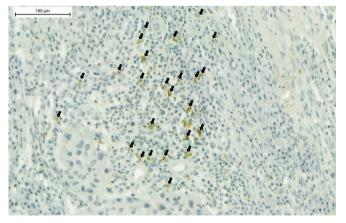

Figure 2. Photomicrograph showing CD57 expression (arrows) at invasive front of low-grade of malignancy OSCC (LSAB; Bar indicates 100 µm).

Table 3. Absolute and relative distribution of CD57 immunoexpression

 in OSCCs according to clinicopathological variables.

	e 1	0		
	CD57 immu	CD57 immunoexpression		
Variables	Low expression n (%)	High expression n (%)	TOTAL n (%)	$p^{(1)}$
Age				
\geq 40 years	18 (56.2)	14 (43.8)	32 (100)	0.121
< 40 years	4 (30.8)	9 (69.2)	13 (100)	
Metastasis to ly	mph nodes			
Absence	12 (42.9)	16 (57.1)	28 (100)	0.299
Presence	10 (58.8)	7 (41.2)	17 (100)	
Clinical Stage (TNM)			
Stages I- II	11 (45.8)	13 (54.2)	24 (100)	0.661
Stages III-IV	11 (52.4)	10 (47.8)	21 (100)	
Histological gra	ade of malignancy			
Low grade	6 (35.3)	11 (64.7)	17 (100)	0.155
High grade	16 (57.1)	12 (42.9)	28 (100)	
(1) Pearson's Chi-	square test			

⁽¹⁾ Pearson's Chi-square test

DISCUSSION

Squamous cell carcinoma is the most common malignant neoplasm of the head and neck region, including oral cavity. Despite advances in treatment, when located in this area, it shows poor prognosis, with 5-year survival rates in less than 40% of cases, representing a major public health issue in the world^{15,16}. Etiology of OSCC is complex and multifactorial, since it can result as a combination of several intrinsic (e.g. genetic, nutritional deficiencies and immunosuppression) and extrinsic factors such as tobacco smoking, alcohol consumption and viruses, especially Human Papilloma Virus (HPV)¹⁷.

Typically, OSCC affects mostly the tongue of men over 60 years old, although epidemiological studies have shown an increased incidence in young adults in recent years¹⁶. There is controversy in the literature regarding the etiology, natural history and prognosis of OSCC affecting younger patients, given that these individuals are not often exposed to typical extrinsic risk factors such as smoking and alcohol consuming^{16,18}. These differences suggest a divergent biology of young-onset OSCC. The demographic characteristics of the present sample, as well as tumor location, agree with those reported in the literature^{1,2,19}. However, most of the individuals reported to have no harmful health habits, such as smoking or alcohol consumption, regardless of age. Currently, important indicators of OSCC aggressiveness include clinical staging, presence of metastases in cervical lymph nodes and some morphological parameters and/or histopathological grading²⁰. OSCC metastasis to cervical lymph nodes occurs in about 33%-45% of cases^{1,15,21}, similar to the rate found in our study. We also observed that patients clinical staging and lymph node metastasis status showed a significant association with histopathological grading, corroborating previous studies²².

Even though traditional classification tools, such as TNM system, provide important source for patient management, it is well known that clinical course can significantly vary among patients with same tumor stage. Therefore, a comprehensive analysis of the tumor immune components and their interactions with tumor cells can portray significant impact in the cancer clinical course, response to treatment and may complement the current tumor classifications.

This is particularly interesting for oral cancer, given that oral tumors microenvironment is rich in immune cells and soluble factors induced and released by these cells²³. Moreover, knowing that aging is accompanied by changes in many functions of human immune system²⁴, one can wonder if the immune reaction occurring in the tumor tissues may show a divergent immune context between young and old patients with OSCC. In this context, we investigated the relationship of OSCC clinicopathological parameters with CD57⁺ cells, which include NK cells.

NK cells constitute an early defense system against foreign and autologous cells suffering from stress (e.g. microbial infection, malignant transformation and physical or chemical injuries), representing the first line of defense against tumors⁶. In solid tumors, high density of NK usually correlates with better prognosis, therefore therapeutic strategies to increase the amount of these cells may improve current immunotherapy protocols^{10,11}.

 $CD57^+$ NK cells are considered as cells in terminal differentiation, comprising cells with high cytotoxic potential, but decreased sensitivity to cytokines and reduced replication capacity⁷. Therefore, the acquisition of CD57 follows the natural differentiation of NK cells, in which $CD57^+$ NK cells are a stable population of mature cells, which increase according to aging and pathogens exposition^{2,6,7}.

Tumor-infiltrating T cells directed against tumorassociated antigens are indicative of a spontaneous intratumoral immune response in cancer patients²⁵⁻²⁷. Differentiation of CD57⁺ T cells within the tumor microenvironment is thought to result from chronic stimulation by tumor antigens²⁸. These cells are considered 'senescent-like' T-cells, although they are not functionally exhausted, since they maintain the capacity to secrete cytokines (e.g. TNF- α and IFN- γ) when exposed to with cognate antigen^{7,8}. Evidences suggest that accumulation of CD57⁺CD8⁺ T cells is a frequent event in different types of cancer, such as renal cell carcinoma²⁹ and gastric cancer¹⁰, while CD57⁺CD4⁺ T cells has been linked to a variety of haemato-oncological diseases³⁰.

Intratumoral evaluations show that a low density of $CD57^+$ inflammatory cell is associated to poor prognosis in patients with OSCCs. Zancope et al.⁵ investigated the CD57 expression in inflammatory cells of oral potentially malignant lesions, OSCCs and SCCs of the lower lip, which usually have a less aggressive clinical course than the intraoral cancer. Their results showed a higher CD57 expression in SCCs of lower lip compared with the other two lesions.

Taghavi et al.¹² showed that CD57 expression was an independent prognostic factor for OSCC, as the high level of CD57⁺ NK cells correlated with longer overall survival for their sample. Türkseven and Oygür¹ demonstrated that intratumoral density of CD57⁺ cells were lower in OSCCs presenting poor prognosis. On the other hand, increase in the proportion of peripheral populations of CD57⁺CD4⁺ and CD57⁺CD8⁺ T-cells were significantly associated to advanced clinical stage, and therefore may act as effector cells for OSCC progression, exerting influence the systemic immunity of patients with OSCC¹⁹.

In our sample there were no significant associations between CD57-positive immune cells and clinicopathological factors, corroborating the results of Taghavi et al.¹² Fraga et al.² showed an association between high CD57⁺ cell density and development of large sized head and neck SCCs and presence of locoregional metastatic disease and suggested that peritumoral infiltration of CD57⁺ inflammatory cells represent senescent-like cells that could be associated with a type of local immunosuppression that might support cancer growth and locoregional metastasis.

Our results can therefore suggest that CD57⁺ immune cells infiltration is a consistent finding in OSCC immune contexture, regardless of clinicopathological variables, which may reflect the cytotoxic activity of CD57⁺ NK cells and chronic stimulation of CD4⁺ or CD8⁺ T cells subpopulations by tumor antigens, supporting an immunoregulatory role for these cells.

CONCLUSION

Histopathological grading of malignancy was associated with the clinical status of the present sample; therefore, reflecting the tumors biological behavior, at least to some extent. The inability to perform phenotypic profiles to differentiate between T or NK cells was the major limitation of the present study. We demonstrated that OSCC's microenvironment is highly infiltrated by CD57⁺ immune cells, regardless of patients age, tumor stage, or morphological grading. Future investigation focusing on specific subsets of CD57⁺ cells can add valuable information about the impact of these inflammatory cells in OSCC microenvironment.

Acknowledgements

None.

Conflicts of interest

The authors declare that they have no conflict of interest.

REFERENCES

- 1. Türkseven MR, Oygür T. Evaluation of natural killer cell defense in oral squamous cell carcinoma. Oral Oncol. 2010;46:e34-7.
- 2. Fraga CA, de Oliveira MV, Domingos PL, Botelho AC, Guimarães AL, Teixeira-Carvalho A, et al. Infiltrating CD57+ inflammatory cells in head and neck squamous cell carcinoma: clinicopathological analysis and prognostic significance. Appl Immunohistochem Mol Morphol. 2012;20:285-90.
- 3. dos Santos Pereira J, da Costa Miguel MC, Guedes Queiroz LM, da Silveira ÉJ. Analysis of CD8+ and CD4+ cells in oral squamous cell carcinoma and their association with lymph node metastasis and histologic grade of malignancy. Appl Immunohistochem Mol Morphol. 2014;22:200-5.
- 4. Burnet FM. Immunological Surveillance. Oxford: Pergamon Press. 1970; p. 240-1.
- Zancope E, Costa NL, Junqueira-Kipnis AP, Valadares MC, Silva TA, Leles CR, et al. Differential infiltration of CD8+ and NK cells in lip and oral cavity squamous cell carcinoma. J Oral Pathol Med. 2010;39:162-7.
- 6. Nielsen CM, White MJ, Goodier MR, Riley EM. Functional significance of CD57 expression on human NK Cells and Relevance to Disease. Front Immunol. 2013;4:422.
- Kared H, Martelli S, Ng TP, Pender SL, Larbi A. CD57 in human natural killer cells and T-lymphocytes. Cancer Immunol Immunother. 2016;65:441-52.
- Lopez-Vergès S, Milush JM, Pandey S, York VA, Arakawa-Hoyt J, Pircher H, et al. CD57 defines a functionally distinct population of mature NK cells in the human CD56dimCD16+ NK-cell subset. Blood. 2010;116:3865-74.
- 9. Batista MD, Tincati C, Milush JM, Ho EL, Ndhlovu LC, York VA, et al. CD57 expression and cytokine production by T cells in lesional and unaffected skin from patients with psoriasis. PLoS One. 2013;8:e52144.

- 10. Ishigami S, Natsugoe S, Tokuda K, Nakajo A, Xiangming C, Iwashige H, et al. Clinical impact of intratumoral natural killer cell and dendritic cell infiltration in gastric cancer. Cancer Lett. 2000;59:103-8.
- 11. Chaput N, Svrcek M, Aupérin A, Locher C, Drusch F, Malka D, et al. Tumour-infiltrating CD68+ and CD57+ cells predict patient outcome in stage II-III colorectal cancer. Br J Cancer. 2013;109:1013-22.
- 12. Taghavi N, Bagheri S, Akbarzadeh A. Prognostic implication of CD57, CD16, and TGF-β expression in oral squamous cell carcinoma. J Oral Pathol Med. 2016;45:58-62.
- 13. Bryne M. Is the invasive front of an oral carcinoma the most important area for prognostication? Oral Dis. 1998;4:70-7.
- 14. Silveira EJ, Godoy GP, Lins RD, Arruda Mde L, Ramos CC, Freitas Rde A, et al. Correlation of clinical, histological, and cytokeratin profiles of squamous cell carcinoma of the oral tongue with prognosis. Int J Surg Pathol. 2007;15:376-83.
- 15. Dissanayaka WL, Pitiyage G, Kumarasiri PV, Liyanage RL, Dias KD, Tilakaratne WM. Clinical and histopathologic parameters in survival of oral squamous cell carcinoma. Oral Surg Oral Med Oral Pathol Oral Radiol. 2012;113:518-25.
- 16. Majchrzak E, Szybiak B, Wegner A, Pienkowski P, Pazdrowski J, Luczewski L, et al. Oral cavity and oropharyngeal squamous cell carcinoma in young adults: a review of the literature. Radiol Oncol. 2014;48:1-10.
- 17. Scully C, Bagan J. Oral squamous cell carcinoma: overview of current understanding of a etiopathogenesis and clinical implications. Oral Dis. 2009;15:388-99.
- Sturgis EM, Cinciripini PM. Trends in head and neck cancer incidence in relation to smoking prevalence: an emerging epidemic of human papillomavirus-associated cancers? Cancer. 2007;110:1429-35.
- Iida M, Takayama E, Naganawa K, Mitsudo K, Adachi M, Baba J, et al. Increase of peripheral blood CD57+ T-cells in patients with oral squamous cell carcinoma. Anticancer Res. 2014;34:5729-34.
- Köhler HF, Kowalski LP. Prognostic impact of the level of neck metastasis in oral cancer patients. Braz J Otorhinolaryngol. 2012;78:15-20.
- 21. Montebugnoli L, Gissi DB, Flamminio F, Gentile L, Dallera V, Leonardi E, et al. Clinicopathologic parameters related to recurrence and locoregional metastasis in 180 oral squamous cell carcinomas. Int J Surg Pathol. 2014;22:55-62.
- 22. Costa Ade L, Araújo Júnior RF, Ramos CC. Correlation between TNM classification and malignancy histological feature of oral squamous cell carcinoma. Braz J Otorhinolaryngol. 2005;71:181-7.
- 23. Whiteside TL. Tricks tumors use to escape from immune control. Oral Oncol. 2009;45:e119-23.
- Ponnappan S, Ponnappan U. Aging and immune function: molecular mechanisms to interventions. Antioxid Redox Signal. 2011;14:1551-85.
- 25. Vivier E, Ugolini U, Blaise D, Chabannon C, Brossay L. Targeting natural killer cells and natural killer T cells in cancer. Nat Rev Immunol. 2012;12:239-52.
- 26. Vesely MD, Kershaw MH, Schreiber RD, Smyth MJ. Natural innate and adaptive immunity to cancer. Annu Rev Immunol. 2011;29:235-71.
- 27. da Silveira EJ, Miguel MC, Lima KC, Freitas Rde A, de Morais Mde L, Queiroz LM. Analysis of local immunity in squamous cell carcinoma of the tongue and lower lip. Exp Mol Pathol. 2010;88:171-5.

- 28. Strioga M, Pasukoniene V, Characiejus D. CD8+ CD28- and CD8+ CD57+ T cells and their role in health and disease. Immunology. 2011;134:17-32.
- 29. Donskov F, von der Maase H. Impact of immune parameters on long-term survival in metastatic renal cell carcinoma. J Clin Oncol. 2006;24:1997-2005.
- 30. Serrano D, Monteiro J, Allen SL, Kolitz J, Schulman P, Lichtman SM, et al. Clonal expansion within the CD4+CD57+ and CD8+CD57+ T cell subsets in chronic lymphocytic leukemia. J Immunol. 1997;158:1482-9.